CHANGING HEALTH TOGETHER

The skeleton - Anterior view

Anterior view of the axial skeleton (gold) and appendicular skeleton (brown)



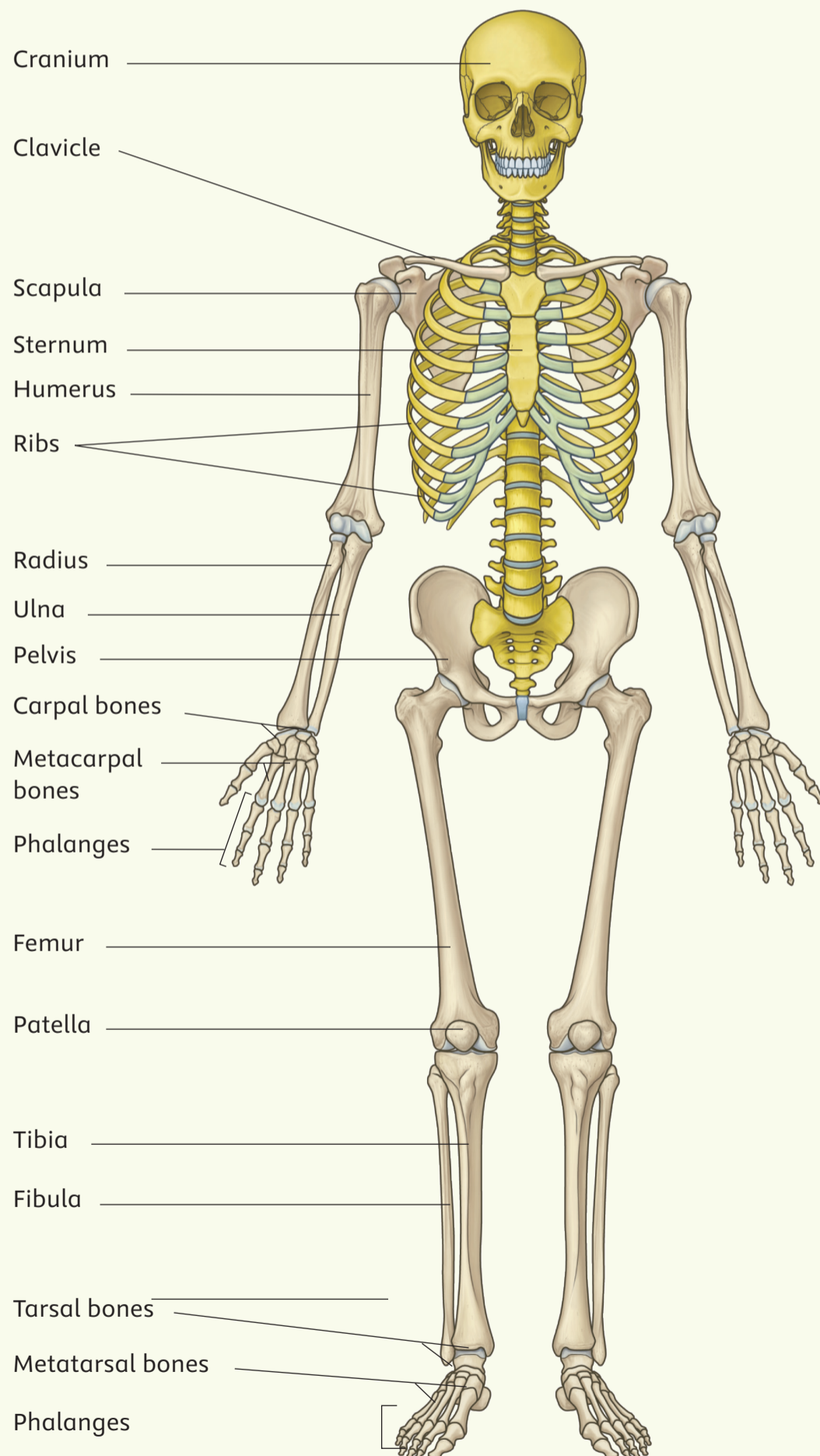

Ross and Wilson
Anatomy and
Physiology 14th edition
Available in print and
on ClinicalKey Student





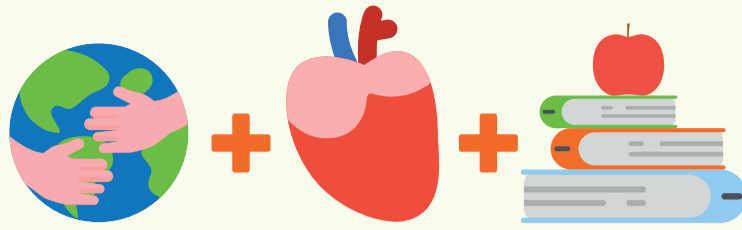

CHANGING HEALTH TOGETHER

Bones of the face - Anterior view



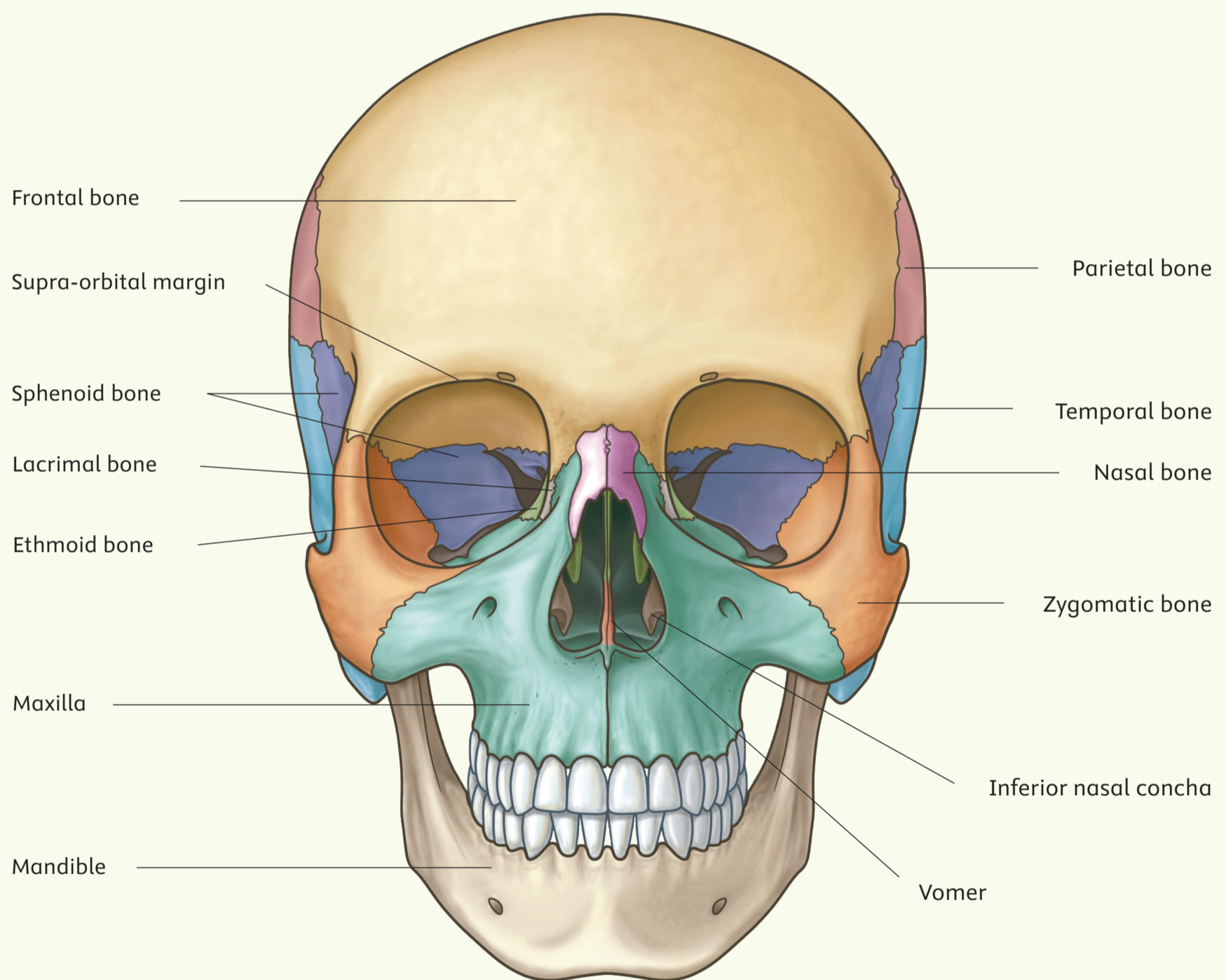

Ross and Wilson
Anatomy and
Physiology 14th edition
Available in print and
on ClinicalKey Student

